

BAREM PROBA PRACTICĂ

CLASA a XI-a

Nr. item	Răspuns corect
1.	B
2.	C
3.	D
4.	D
5.	C
6.	D
7.	B
8.	D
9.	B
10.	B
11.	C
12.	C
13.	B
14.	D
15.	D
16.	A
17.	D
18.	D
19.	D
20.	C
21.	A
22.	B
23.	A
24.	C
25.	D
26.	B
27.	D
28.	C
29.	B
30.	B

PREȘEDINTE COMISIE

PROF. UNIV. DR. LEONARD AZAMFIREI

BAREM PROBA PRACTICĂ – ONB 2025

Nr. crt.	Tipul preparatului	Denumirea preparatului	Imaginea microscopică
1	P1	Secțiune – țesut conjunctiv cartilagos hialin din trahee	
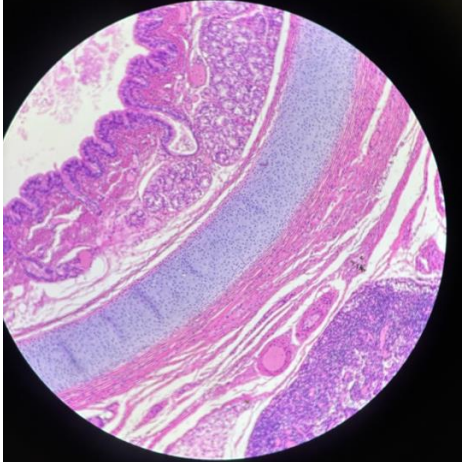

2	P2	Secțiune – țesut conjunctiv osos compact	
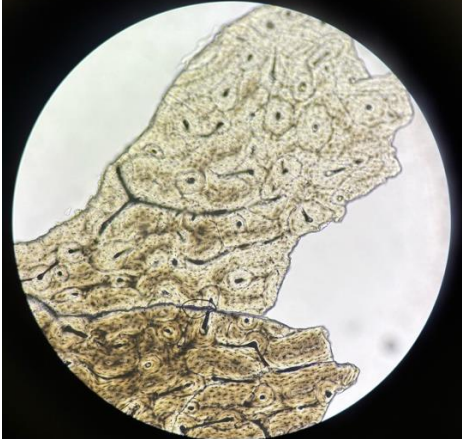

3	P3	Secțiune – țesut muscular neted visceral din colon	

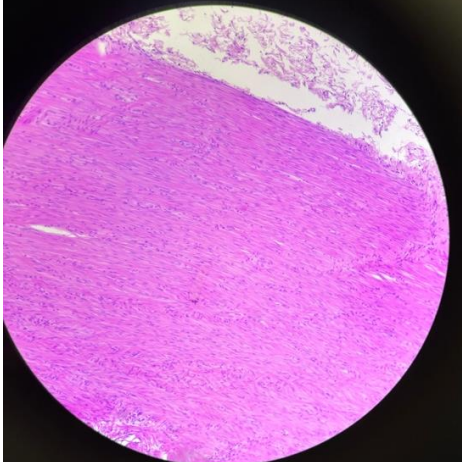

4	P4	Secțiune prin testicul	
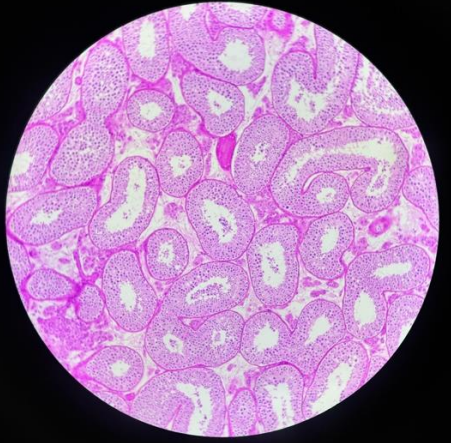

5	P5	Secțiune prin piele	
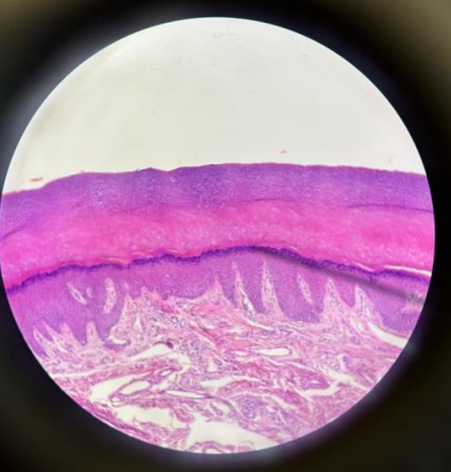

6	P6	Secțiune prin timus	
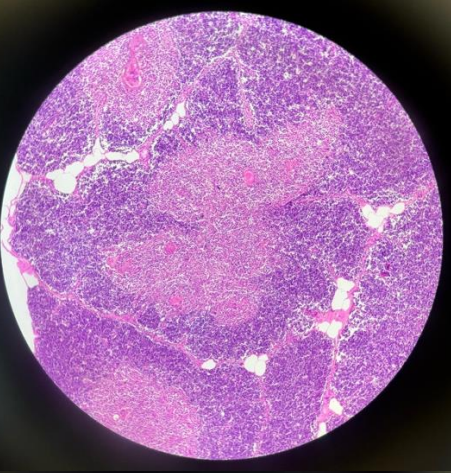

7	P7	Secțiune prin ficat	

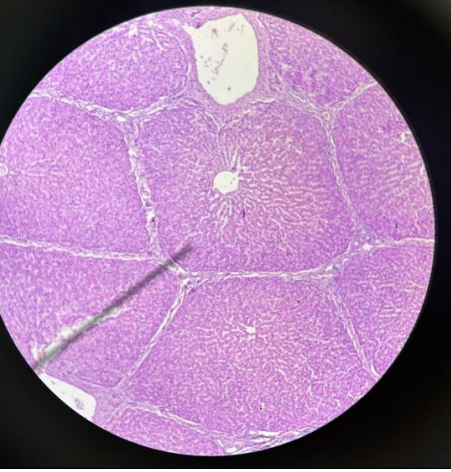

8	P8	Secțiune prin pancreas			
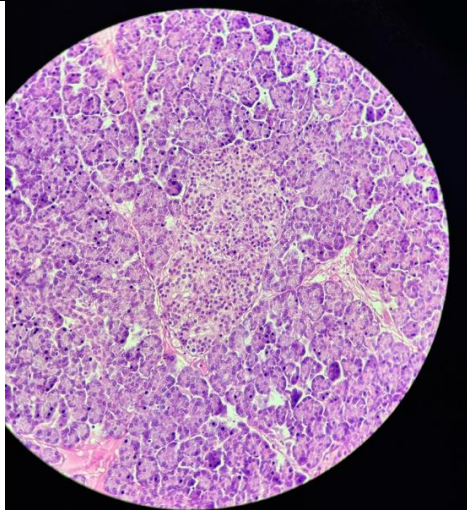

9	P9	Secțiune prin glanda suprarenală			
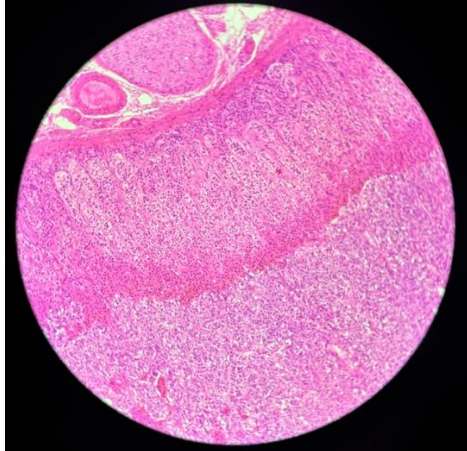

10	P10	Secțiune prin cerebel			

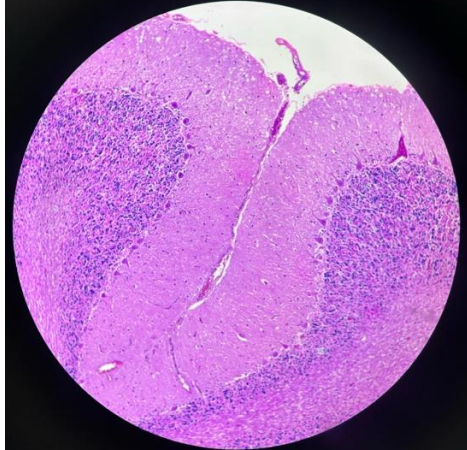

Organe:

1. Stomac
2. Intestin subțire
3. Intestin gros
4. Inima
5. Rinichi
6. Plămâni
7. Ficat
8. Stern

